# Artificial Intelligence Applications In Dentistry 8

#### Gave Keser<sup>1</sup>

### Filiz Namdar Pekiner<sup>2</sup>

#### Abstract

In terms of new technologies that continue to have an impact on daily life, artificial intelligence (AI) covers a wide range. Due to the development of AI, it is now feasible to analyze large amounts of data, which enhances decision-making by supplying accurate information. Dentistry, which is intertwined with technology, is an area open to development with artificial intelligence applications. AI applications come to the fore in areas such as diagnosis of various pathologies, planning of complex treatments and robotic surgery. The aim of this section is to review the current and potential uses of AI applications in dentistry, to examine the innovations and possible contributions to the field.

### Introduction

In the 1950s, the concept of creating machines that can carry out tasks that are typically handled by people became known as artificial intelligence (AI) (1-7). John McCarthy first proposed the idea of artificial intelligence in 1956 (8). Artificial intelligence is a branch of science and engineering that deals with the comprehension of "intelligent behavior" by computer systems and the development of objects that display this behavior. In other words, AI is the ability of machines to learn and solve problems by imitating human cognitive processes (9-11).

The goal of the computer science field of AI is to comprehend and create intelligent beings, frequently manifested as computer programs. It is a series of actions intended to carry out a certain task. In the past, hand-written rules were applied by artificially intelligent systems to the particular problems they were designed to tackle (5,6,11-13) The system had to be manually fine-tuned by subject-matter specialists, who also needed to have engineering expertise particular to the work at hand. For instance, a system

<sup>2</sup> Prof., Marmara University, Faculty of Dentistry, Department of Dentomaxillofacial Radiology, fpekiner@gmail.com, Orcid: 0000-0001-7426-5587



<sup>1</sup> Assoc. Prof., Marmara University, Faculty of Dentistry, Department of Dentomaxillofacial Radiology, gayekeser@hotmail.com, Orcid: 0000-0001-7564-4757

created to find lesions in medical imaging would search for lumps with an odd color and a certain form. The system's fine-tunable components may include a spectrum of colors that represent healthy tissue or the bare minimum lengths and widths of possible lumps. Nowadays, medicine most commonly uses a branch of AI called machine learning (ML) and, more recently, deep learning (12-16) (Figure 1).

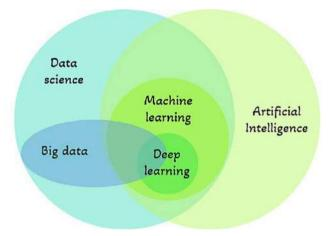

Figure 1. Key elements of artificial intelligence systems. (17)

# Machine learning

ML refers to the area of AI in which learning is carried out automatically without the need for data collection. ML is a subtype of AI that mimics the human brain by learning to solve problems, detecting patterns, correcting errors on its own, categorizing data, and carrying out these tasks repeatedly (1-3,12-14).

ML algorithms are trained to give an accurate specific answer by studying or learning from a large number of manually entered data. It is one of the parts in artificial intelligence that provides information to computer systems with data and observations without being programmed in the real sense. This allows the computer to correctly generalize a setting by adjusting parameters within the algorithm to achieve the fit between input and output data. For example, a machine learning algorithm can recognize or detect a lymph node as normal or abnormal in the head and neck image if trained by the radiologist by analyzing thousands of such images labeled as normal or abnormal (2,4,17,18). Feeding directly on medical data, ML can help prevent errors from cognitive bias or human bias.

# Deep learning

It is part of representational learning that relies on multiple layers of learning to learn the representation of data with various distinctive features. Using the system in a hierarchical configuration, this algorithm creates multiple layers to detect simple features such as lines, edges, and textures to further and complex lesions or entire organs. Deep learning, from a comprehensive series of normal images, to a hierarchical standard of a particular image type can perform significantly better by learning its representation (1-5,18,20) (Figure 2).

# Figure 2. Schematic representation of working of Artificial Intelligence models. (a)Black box AI model. (b) Recent AI models (2)

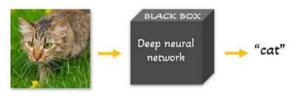

The Black Box Al model classifies the image as "cat".

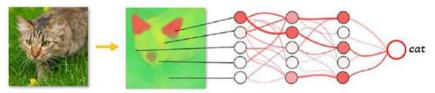

Image classified as "cat" because of cat's ears and nose.

# Artificial neural networks

Artificial Neural networks (ANN) are computer systems inspired by the biological neural networks that make up the human brain. Such systems learn to perform tasks by considering examples, often without being programmed with task-specific rules (1-5,16,21). This includes a network of highly interconnected computer processors capable of learning from past examples, analyzing nonlinear data, processing imprecise information, and applying the model to independent data. The artificial neuron, a mathematical non-linear model that was modeled after the human neuron, is the fundamental component of any ANN (3,5,16). An artificial neural network is created that seeks to solve a particular problem, such image classification,

by stacking and concatenating artificial neurons and linking those layers using mathematical operations. Neural networks are the most commonly used algorithms for image analysis today (19-23). There are several varieties of deep neural networks. Convolutional and recurrent neural networks (RNNs and CNNs) are both employed in practice. Speech and language are examples of the sequential input data that RNNs can handle. CNNs are trained to manage data having a topology resembling a grid, such as 2D and 3D images (21,24-26) (Figure 3).

# Figure 3. Example of a CNN used to predict dental diseases based on information extracted from a panoramic radiography (26)

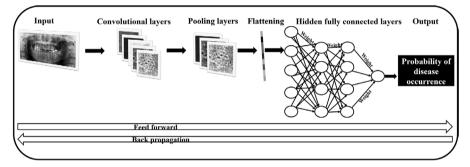

Technology is developing quickly, often even exceeding scientific confirmations and breakthroughs. Modern tools may make it possible to combine inputs from several units, creating a more effective method for tackling challenging issues (26,27). This is unquestionably true in the field of oral healthcare, where the growth in information, data, and knowledge storage has prompted the creation of new technologies and ways for people to connect with machines. In this regard, the phrases AI, ML, and DL are now often used in a variety of areas of modern day life, including the medical field and dentistry (27-30).

Due to the demand for greater patient care and precise diagnosis, AI technology has impacted the healthcare industry. Studies on artificial intelligence (AI), which are developing and gaining traction, have the potential to transform and enhance numerous fields, including dentistry (4,5,16, 31-33) (Figure 4). These improvements are accelerated by factors including the rise in computing power, the ease of access to global knowledge, and the availability of big data that is suitable for AI applications in the healthcare sector. Studies on AI mostly try to use computers to solve potential issues that can be resolved using the human brain and talent. In this way, AI is comparable

to a creature that is fed digital data (31-34). The accuracy, dependability, and effectiveness of machine learning models are influenced by the quality and quantity of digital data. Nowadays, technology is embedded into every aspect of dentistry. This indicates that it is an area that may be improved upon and employed for applications using artificial intelligence (2,3,5,15,16,31).

Figure 4. Applications of AI in different subfields of dentistry (35)

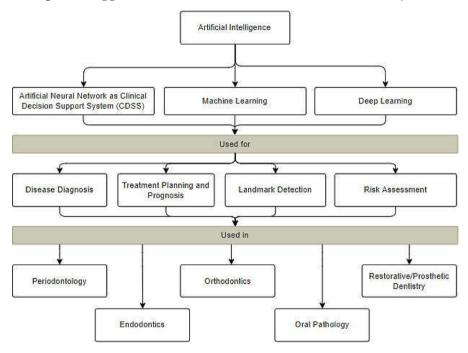

# AI in In Dental Radiology

Deep learning algorithms have lately been used for medical image processing, and they have showed promise in a range of applications. Dental radiology research has been emphasized due to its adaptation of image processing tools (2,5,12,13,35,36). With artificial learning models, it is possible to detect the structures to be examined in a radiograph, to separate (segment) or classify the other data in the image (10,11,37,38). Panoramic radiographs are the most widely used radiological diagnostic tool in dentistry. It can be noted that the initial research on tooth numbering on panoramic radiography were presented when the first AI studies in oral and maxillofacial radiology were started (39). Bilgir et al. evaluated he diagnostic performance of an AI system based on a deep convolutional neural network method to detect and number teeth on panoramic radiographs.With an average sensitivity of 0.987 and a precision of 0.9945, the trained model had a high sensitivity comparable to that of an expert (Figure 5) (40).

Figure 5. An artificial intelligence approach to automatic tooth detection and numbering in panoramic radiographs (40)

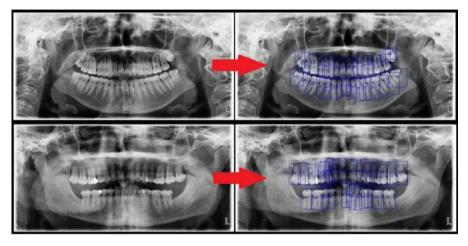

Several task-specific AI studies have started using radiography in recent years. Researchers stated that by using a CNN designed for the detection of benign tumors in the jaws called keratocystic odontogenic tumors and ameloblastomas on panoramic radiographs, they were able to create an algorithm that diagnoses conditions with a level of precision comparable to that of expert clinicians (41). In another study, a CNN model was created for the diagnosis of osteoporosis in panoramic radiographs. When the radiographs the algorithm identified were compared to those examined by experts, it was shown that the CNN accurately identified osteoporosis in each case (42). In their study examining the effectiveness and performance of artificial intelligence (AI) in the detection of osteoporosis, Lee et al. used deep convolutional neural network (DCNN) based computer aided diagnosis (CAD) systems for the detection of osteoporosis using panoramic radiographs and achieved quite high results, even when compared to qualified oral and maxillofacial radiologists (43).

Many maxillofacial cysts and/or tumors might be challenging for general practitioners to classify and diagnose. Even radiologists often struggle to make accurate diagnoses in difficult circumstances and must send patients for biopsies in order to make a certain diagnosis. The use of AI in the clinical setting to automatically diagnose lesions or tumors would be very beneficial. Moreover, Abdolali et al. (44) proposed a model based on asymmetry analysis to automatically segment radicular cysts, dentigerous cysts, and

keratocysts using Cone Beam Computed Tomography (CBCT) which is an advancing area of imaging specifically designed for maxillofacial region and can provide three dimensional images of hard and soft tissue structures with lower dose of radiation (45-46). The proposed approach has been validated on clinical datasets with different jaw cysts. Using the proposed framework in the study , high true positive and low false positive values were obtained. Yet, developing a fully automated model that can identify cysts and/or tumors remains a challenge.

AI- based computer-aided detection and diagnosis are being utilized to improve the quality, efficiency, and affordability of US imaging, which has led to an increase in US acceptability for musculoskeletal assessments (47). Keser et al. aimed to evaluate the effectiveness of a deep convolutional neural network (D-CNN)-based AI system for masseter muscle detection and segmentation on US images (Figure 6) (48). The artificial intelligence deep learning model known as U-net provided the detection and segmentation of all test images, and when the success rate in the estimation of the images was evaluated, the F1, sensitivity and precision results of the model were 1.0, 1.0 and 1.0, respectively. The authors stated that AI shows promise in automatic segmentation of masseter muscle on ultrasonography images and this strategy can aid surgeons, radiologists, and other medical practitioners in reducing diagnostic time.

#### Figure 6. The images show the masseter muscle measurements performed on ultrasonographic images using AI Models (CranioCatch, Eskisehir-Turkey) (48)

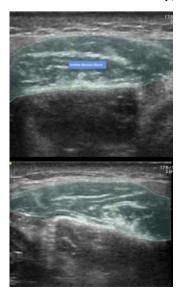

In addition to radiology, another area where AI is used for diagnosis in dentistry is the detection of oral diseases. AI can help with early detection and reduce the mortality and morbidity linked to oral cancer. Moreover Aubreville et al. (49) employed DL to detect oral cancer. The specificity and accuracy of this approach were both 90%. Warin et al. (50) created an automated classification and detection model for oral cancer screening using CNN deep learning methods. DenseNet121 and faster R-CNN were used to generate the classification and detection models, respectively. The DenseNet121 and faster R-CNN algorithms were shown to have adequate potential for classification and detection of malignant lesions in oral photographic images.

To summarize, it is truly possible to make accurate diagnoses and give correct suggestions thanks to the recent, rapid development of AI technology specifically designed for dental professionals. At present, although AI methods are improving enough to make radiological diagnosis that will strengthen the dental profession, the development of the limits of use also gains importance.

### AI in Oral and Maxillofacial Surgery

In order to prevent possible complications before the surgical operation is performed, detailed detection of anatomical landmarks can be made with AI algorithms. In this way, it is possible to preserve important anatomical structures and to complete the operations in a shorter time (3,37). Using CBCT images, Orhan et al. (51) examined the accuracy in identifying impacted third molars using an AI model. The AI model performed with 86.2% accuracy in determining the link of these teeth to anatomical structures. Another research used a deep convolutional CNN on panoramic radiographs to assess the complexity of third molar extractions. Success rates in detecting its connection to the ramus were 82.03%, 90.2%, and 78.9%, respectively (52). In addition, postoperative edema following tooth extraction has been predicted using AI technology. In order to predict postoperative facial edema following the extraction of impacted mandibular third molars, Zhang et al. (53) created an AI model. The model performed well and had a 98% accuracy rate. In another aspect, Kim et al. (54) used five alternative machine learning algorithms based on medication and C-terminal telopeptide (CTX) level values to determine the likelihood of bisphosphonate-related osteonecrosis developing following tooth extraction. The study revealed that machine learning, particularly the random forest model (97.3%) and ANN (91.5%), performed better than the traditional technique.

One of the more challenging problems for dentists is the diagnosis and treatment of temporomandibular joint (TMJ) diseases (37). An artificial neural network model was developed for a research with the goal of identifying internal TMJ pathologies from normal joint structure (55). To identify anterior disc displacements with and without unilateral or bilateral reduction, the model has been trained and evaluated. Although the model's sensitivity and specificity values for each instance are not high, it has been suggested that by expanding the data set, the model can be used as a supporting system for clinical diagnosis.

#### AI in Periodontology

Periodontal diseases are characterized by inflammation of the periodontium and can lead to tooth loss if left untreated (3). Various studies have been conducted on AI and DCNN applications in periodontology. Using 1044 periapical radiography pictures, Lee et al. (56) employed a CNN method to identify periodontally risky teeth, classifying them as healthy, moderate, and severe. The lowest and highest accuracy were computed independently for the mandible and maxilla, and they came out with 73.4% and 82.8%, respectively. The authors claimed that their CNN approach appeared to have a lot of promise because it accurately predicted the identification of teeth with periodontal insufficiency. Moreover, Alalharith et al. (57) reported that the success rate in the automatic detection of periodontal disease in patients receiving orthodontic treatment was 77.1%. In another study, Cha et al. (58) evaluated alveolar bone loss by detecting implants on periapical radiographs with the AI model they developed and reported that there was no significant difference between the model and dentists. Therefore, they stated that the model can be used in the detection of peri-implantitis. Thanathornwong and Suebnukarn (59) used a faster regional CNN system to analyze periodontally compromised teeth from 100 panoramic radiographs. The authors reported that the proposed system could be used to quickly detect periodontally compromised teeth and sensitivity, specificity, and precision were reported to be 0.84, 0.88, and 0.81, respectively.

One of the early signs of periodontal disease is gingival inflammation. A study reported a classifier CNN model with intraoral photographs to detect gingival inflammation. The algorithm colors the gingival areas that it predicts to be inflamed by performing pixel-based segmentation in the photographs. Although sensitivity and specificity tests do not give sufficient results for clinical practice yet, it has been introduced as an application that can give a preliminary idea to patients and clinicians (60). In short, it can be

clearly stated that AI offers great potential to use a CNN system on periodontal radiography images as a decision-support tool for dental professionals while making diagnoses and designing treatment plans.

# AI in Orthodontics

Anatomical point detection, extraction-versus-non-extraction orthodontic treatment, skeletal classification, determining the growth and development period, and orthognathic surgery are just a few of the analyses that AI may be utilized for (3, 37,61). Xie et al. (62) evaluated the need for tooth extraction before orthodontic treatment on lateral cephalometric radiographs with AI algorithms and ANN model used was successful with 80% accuracy. Moreover Kunz et al. (63) reported that there was no significant difference in the results obtained in landmark detection between the AI model and the dentist. On the other hand, using lateral cephalograms, Yu et al. (64) demonstrated modified DenseNet that has been pre-trained with ImageNet weights. The accuracy of the model was 95.70% higher than that of five orthodontists. Using YOLOv3 on 1311 cephalograms, Park et al. performed landmark detection. With a 5% greater accuracy compared to top benchmarks, the model was successful in detecting 80 landmarks. Moreover, the use of attention-based networks in landmark identification has been intensively investigated (65). Successful results have also been obtained in orthognathic surgery planning with AI. Choi et al. (66) developed an AI model for the diagnosis of patients who will receive orthodontic treatment, both requiring and not requiring surgery, and the model showed a high performance of 96%.

# AI in Restorative Dentistry

Several researchers have investigated at the use of AI in restorative dentistry. In order to accurately plan treatment utilizing clinical examples, Lee et al. suggested a machine learning technique based on a decision tree to evaluate the tooth prognosis. The accuracy of the model was 84.1% (67). Abdalla-Aslan et al. suggested a cubic SVM-based technique employing panoramic radiographs. The model may be able to identify and categorize dental restorations in order to improve patient health (68).

Cantu et al. (69) compared the performance of experienced dentists with the AI model they developed in the diagnosis of caries on bite-wing radiographs. In the study, the algorithm was found to have a significantly higher accuracy rate (80%) than dentists (71%). Askar et al. (70) performed the detection of white spot lesions in intraoral photographs with the DL method, and the system showed an accuracy of over 80%. Therefore it can be stated that DL supported AI models will be an effective caries diagnosis method in the coming years (2,3).

#### AI in Endodontics

Artificial intelligence algorithms for the identification of periapical disease and can benefit from the properties of periapical radiolucency (71). Models to classify the severity of periapical lesions in relation to the diagnosis of periapical disease were published by Carmody et al (72). A deep learning algorithm model can identify periapical radiolucencies on panoramic radiographs as precisely as 24 oral and maxillofacial surgeons, according to Endres et al (73). According to Orhan et al.'s findings (5), the AI system was able to accurately identify 142 out of 153 periapical lesions with a detection accuracy rate of 92.8%. The detection of cystic lesions has been done using artificial neural networks (74). Additionally, Flores et al. (75) established a methodology to separate granuloma from periapical cysts using CBCT images. It is valued highly in clinical practice because it allows periapical lesions to recover following root canal therapy without the need for surgery.

The efficiency of nonsurgical root canal treatment depends critically on an understanding of the various types of roots and root canal systems. An automatic, three-dimensional teeth segmentation using the CNN method was demonstrated by Lahoud et al.(78). The researchers showed that artificial intelligence outperformed human operators while working substantially quicker in a clinical reference evaluation of 433 cone-beam computed tomographic segmentations of teeth.

#### Conclusion

Throughout the past ten years, artificial intelligence has made a significant contribution to several subfields of dentistry. AI has a wide range of functions and applications in the health-care industry. The continuous use of AI in dentistry will help researchers and clinicians combine several fields of expertise and enhance patient care. Nonetheless, it is crucial to be mindful of any mistakes that might be made when using AI systems to evaluate data. Nowadays, it makes sense to merge AI technology with traditional approaches in order to reduce output mistakes.

# REFERENCES

- Özkesici MY, Yılmaz S. Oral ve maksillofasiyal radyolojide yapay zeka. Sağlık Bilimleri Dergisi. 2021; 30(3): 346-351.
- Schwendicke, F, Samek W, Krois J. Artificial Intelligence in Dentistry: Chances and Challenges. Journal of Dental Research. 2020; 99:769 - 774.
- 3) Ünsal BK Orhan L. Diş Hekimliğinde Yapay Zeka Uygulamaları. Ankara Üniversitesi Tıp Fakültesi Mecmuası. 2022;75(Suppl 1):46-49.
- 4) Khanna SS, Dhaimade PA. Artificial intelligence: Transforming dentistry today. Indian J Basic Appl Med Res. 2017;6 (4):161-167.
- Orhan K, Bayrakdar IS, Ezhov M, Kravtsov A, Özyürek T. Evaluation of artificial intelligence for detecting periapical pathosis on cone-beam computed tomography scans. Int Endod J. 2020;53(5):680-689.
- 6) Jha S, Topol E J. Adapting to artificial intelligence:radiologists and pathologists as information specialists. JAMA. 2016;316(22): 2353–2354.
- 7) Chan S, Siegel EL. Will machine learning end the viability of radiology as a thriving medical specialty? Br J Radiol. 2019;91: 20180416.
- Allen B Jr, Seltzer SE, Langlotz CP, et al. A road map for translational research on artificial intelligence in medical imaging: From the 2018 National Institutes of Health/RSNA/ACR/The Academy Workshop. J Am Coll Radiol. 2019;16:1179-1189.
- 9) Lee JG, Jun S, Cho YW, et al. Deep learning in medical imaging: General Overview. Korean J Radiol. 2017;18:570-584.
- Nichols JA, Herbert Chan HW, Baker MAB. Machine learning: Applications of artificial intelligence to imaging and diagnosis. Biophys Rev. 2019;11:111-118.
- 11) Khanagar SB, Al-Ehaideb A, Maganur PC, et al. Developments, application, and performance of artificial intelligence in dentistry - A systematic review. J Dent Sci. 2021;16:508-522.
- 12) Nguyen TT, Larrivée N, Lee A, Bilaniuk O, Durand R. Use of artificial intelligence in dentistry: Current clinical trends and research advances.J Can Dent Assoc. 2021;87:17
- Yu KH, Beam AL, Kohane IS. Artificial intelligence in healthcare. Nat Biomed Eng. 2018;2(10):719-31.
- 14) Schmidhuber J. Deep learning in neural networks: an overview. Neural Netw. 2015;61:85-117.
- 15) Tuzoff DV, Tuzova LN, Bornstein MM, Krasnov AS, Kharchenko MA, Nikolenko SI, et al. Tooth detection and numbering in panoramic radiographs using convolutional neural networks. Dentomaxillofac Radiol. 2019;48(4):20180051.

- 16) Agrawal P, Nikhade P. Artificial intelligence in dentistry: Past, present, and future. Cureus. 2022; 14(7): e27405.
- Hwang JJ, Azernikov S, Efros AA, Yu SX. Learning beyond human expertise with generative models for dental restorations. 2018; arXiv:1804.00064.
- Ishak WHW, Siraj F. Artificial intelligence in medical application: an exploration. Health Informatics Europe Journal. 2002; 16.
- 19) Jiang F, Jiang Y, Zhi H, et al. Artificial intelligence in healthcare: past, present and future. Stroke and Vascular Neurology. 2017; 2:230-243.
- 20) Salari N, Shohaimi S, Najafi F, Nallappan M, Karishnarajah I. A novel hybrid classification model of genetic algorithms, modified k-nearest neighbor and developed backpropagation neural network. PLOS ONE. 2014; 9:e112987.
- 21) Önder M, Orhan K. Diş hekimliğinde yapay zekâ: Yazarlar ve hakemler için bir kontrol listesi. Aydın Ü, editör. Diş Hekimliğinde Tanıya Yönelik Araştırmalarda Gereç ve Yöntemler. 1. Baskı. Ankara: Türkiye Klinikleri. 2022. p.1-6.
- 22) Ekert T, Krois J, Meinhold L, et al. Deep learning for the radiographic detection of apical lesions. J Endodontics. 2019;45(7):917-22.e5.
- 23) Lee JH, Han SS, Kim YH, Lee C, Kim I. Application of a fully deep convolutional neural network to the automation of tooth segmentation on panoramic radiographs. Oral Surg Oral Med Oral Pathol Oral Radiol. 2020;129(6):635-642.
- 24) Anwar SM, Majid M, Qayyum A, Awais M, Alnowami M, Khan MK. Medical Image Analysis using Convolutional Neural Networks: A Review. J Med Syst. 2018 Oct 8;42(11):226.
- 25) Yasaka K, Akai H, Kunimatsu A, Kiryu S, Abe O. Deep learning with convolutional neural network in radiology. Jpn J Radiol. 2018;36(4):257-272.
- 26) Leite AF, Vasconcelos KF, Willems H, Jacobs R. Radiomics and Machine Learning in Oral Healthcare. Proteomics Clin Appl. 2020;14(3):e1900040.
- 27) Slavkin HC. Evolution of the scientific basis for dentistry and its impact on dental education: past, present, and future. J Dent Educ. 2012 Jan;76(1):28-35
- 28) Beregi JP, Zins M, Masson JP, Cart P, Bartoli JM, Silberman B, Boudghene F, Meder JF; Conseil national professionnel de la radiologie et imagerie médicale. Radiology and artificial intelligence: An opportunity for our specialty. Diagn Interv Imaging. 2018;99(11):677-678.
- 29) Park WJ, Park JB. History and application of artificial neural networks in dentistry. Eur J Dent. 2018;12(4):594-601.

- 30) Pesapane F, Codari M, Sardanelli F. Artificial intelligence in medical imaging: threat or opportunity? Radiologists again at the forefront of innovation in medicine. Eur Radiol Exp. 2018;2(1):35.
- 31) Chen YW, Stanley K, Att W. Artificial intelligence in dentistry: current applications and future perspectives. Quintessence Int. 2020;51(3):248-257.
- 32) McCarthy J, Minsky ML, Rochester N, Shannon CE. A proposal for the dartmouth summer research project on artificial intelligence. AI Magazine. 2006;27:12-12.
- 33) Alexander B, John S, Aralamoodu PO.Artificial intelligence in dentistry: current concepts and apeep into the future. International Journal of Advanced Research. 2018; 6:1105-1108.
- 34) Thrall JH, Li X, Li Q, et al. Artificial intelligence and machine learning in radiology: opportunities, challenges, pitfalls, and criteria for success. Jounal of the American College of Radiology. 2018; 15:504- 508.
- 35) Fatima A, Shafi I, Afzal H, Díez IDLT, Lourdes DR-SM, Breñosa J, Espinosa JCM, Ashraf I. Advancements in dentistry with artificial intelligence: current clinical applications and future perspectives. Healthcare. 2022; 10(11):2188.
- 36) Keser G, Bayrakdar IS, Pekiner FN, Özer Çelik Ö, Orhan K: A deep learning approach for masseter muscle segmentation on ultrasonography. J Ultrason. 2022; 22: e204–e208.
- 37) Büyük C. Dişhekimliğinde yapay zeka. In: Yapay zeka ve büyük veri teknolojileri ve yaklaşımları. Sağıroğlu Ş, Demirezen Mu, eds. 1.ed.İstanbul: Nobel Kitabevi;2020:233-256.
- Yaji A. Artificial intelligence in dento-maxillofacial radiology. Acta Sci Dent Sci.2019; 3, 116-121.
- 39) Aydın KC. Ağız, diş ve çene radyolojisinde yapay zekâ uygulamaları neler yapabiliyor? Ateş HF, Cesur Aydın K, editörler. Diş Hekimliğinde Yapay Zekâ Uygulamaları. 1. Baskı. Ankara: Türkiye Klinikleri; 2023. p.9-15.
- 40) Bilgir E, Bayrakdar İŞ, Çelik Ö, Orhan K, Akkoca F, Sağlam H, Odabaş A, et al. An artificial intelligence approach to automatic tooth detection and numbering in panoramic radiographs. BMC Med Imaging. 2021;21:124.
- Poedjiastoeti W, Suebnukarn S. Application of convolutional neural network in the diagnosis of jaw tumors. Healthc Inform Res.2018; 24 (3): 236–241.
- 42) Jae-Seo L, Adhikari S, Liu L, Jeong HG, Kim H, Yoon S. (2019) Osteoporosis detection in panoramic radiographs using a deep convolutional neural network-based computer-assisted diagnosis system: a preliminary study. Dentomaxillofac Radiol. 48.120170344.

- 43) Lee JS, Adhikari S, Liu L, Jeong HG, Kim H, Yoon SJ. Osteoporosis detection in panoramic radiographs using a deep convolutional neural networkbased computer-assisted diagnosis system: a preliminary study. Dentomaxillofac Radiol. 2019;48:20170344.
- Abdolali F, Zoroofi RA, Otake Y, Sato Y. Automatic segmentation of maxillofacial cysts in cone beam CT images. Comput Biol Med. 2016; 72:108-119.
- 45) Kumar V. Applications of Cone Beam Computed Tomography (CBCT) in implant treatment planning. JSM Dent. 2013; 1: 1008.
- 46) Scarfe WC, Farman AG, Sukovic P. Clinical Applications of Cone-Beam Computed Tomography in dental practice. J Can Dent Assoc. 2006; 72:75-80.
- 47) Woo SY, Lee SJ, Yoo JY, Han JJ, Hwang SJ, Huh KH et al.: Autonomous bone reposition around anatomical landmark for robotassisted orthognathic surgery. J Craniomaxillofac Surg. 2017; 45: 1980–1988.
- 48) Keser G, Bayrakdar IS, Pekiner FN, Özer Çelik Ö, Orhan K: A deep learning approach for masseter muscle segmentation on ultrasonography. J Ultrason. 2022; 22: e204–e208.
- 49) Aubreville M, Knipfer C, Oetter N, et al. Automatic classification of cancerous tissue in laserendomicroscopy images of the oral cavity using deep learning. Sci Rep. 2017;7(1):11979.
- 50) Warin K, Limprasert W, Suebnukarn S, Jinaporntham S, Jantana P. Automatic classification and detection of oral cancer in photographic images using deep learning algorithms. J Oral Pathol Med. 2021;50(9):911-918.
- 51) Orhan K, Bilgir E, Bayrakdar IS, Ezhov M, Gusarev M, Shumilov E. Evaluation of artificial intelligence for detecting impacted third molars on cone beam computed tomography scans. J Stomatol Oral Maxillofac Surg.2021;122:333-337.
- 52) Yoo JH, Yeom HG, Shin W, et al. Deep learning based prediction of extraction difficulty for mandibular third molars. Sci Rep. 2021;11:1954.
- 53) Zhang W, Li J, Li ZB, Li Z. Predicting postoperative facial swelling following impacted mandibular third molars extraction by using artificial neural networks evaluation. Sci Rep. 2018;8:12281.
- 54) Kim DW, Kim H, Nam W, Kim HJ, Cha IH. Machine learning to predict the occurrence of bisphosphonaterelated osteonecrosis of the jaw associated with dental extraction: A preliminary report. Bone.2018; 116: 207-214.
- 55) Bas B, Ozgonenel O., Ozden, B, Bekcioglu B, Bulut E et al. Use of artificial neural network in differentiation of subgroups of temporomandib-

ular internal derangements: a preliminary study. J Oral Maxillofac Surg. 2012; 70 (1): 51-59.

- 56) Lee JH, Kim DH, Jeong SN, Choi SH. Diagnosis and prediction of periodontally compromised teeth using a deep learning-based convolutional neural network algorithm. J Periodontal Implant Sci. 2018;48:114-123
- 57) Alalharith DM, Alharthi HM, Alghamdi WM, et al. A deep learning-based approach for the detection of early signs of gingivitis in orthodontic patients using faster region-based convolutional neural networks. Int J Environ Res Public Health. 2020;17:8447.
- 58) Cha JY, Yoon HI, Yeo IS, Huh KH, Han JS. Peri-implant bone loss measurement using a region-based convolutional neural network on dental periapical radiographs. J Clin Med. 2021;10:1009.
- 59) Thanathornwong B, Suebnukarn S. Automatic detection of periodontal compromised teeth in digital panoramic radiographs using faster regional convolutional neural networks. Imaging Sci Dent. 2020;50:169-174.
- 60) Rana A, Yauney G, Wong L C, Gupta O, Muftu A et al.Automated segmentation of gingival diseases from oral images. In 2017 IEEE Healthcare Innovations and Point of Care Technologies (HI-POCT). 2017:144-147.
- 61) Büyük SK, Hatal S. Artificial intelligence and machine learning in orthodontics. Ortadogu Medical Journal. 2019; 11 (4):517-523.
- 62) Xie X, Wang L, Wang A. Artificial neural network modeling for deciding if extractions are necessary prior to orthodontic treatment. Angle Orthod. 2010;80:262-266.
- 63) Kunz F, Stellzig-Eisenhauer A, Zeman F, Boldt J. Artificial intelligence in orthodontic: Evaluation of a fully automated cephalometric analysis using a customize convolutional neural network. J Orofac Orthop. 2020;81:52-68.
- Yu HJ, Cho SR, Kim MJ, et al. Automated Skeletal Classification with Lateral Cephalometry Based on Artificial Intelligence. J Dent Res 2020; 99: 249- 256. 20200124.
- 65) Park JH, Hwang HW, Moon JH, Yu Y, Kim H, Her SB, Srinivasan G et al. Automated identification of cephalometric landmarks: Comparisons between the latest deep-learning methods YOLOV3 and SSD. Angle Orthod. 2019; 89: 903–909.
- 66) Choi HI, Jung SK, Baek SH, Lim WH, Ahn SJ, Yang IH et al. Artificial intelligent model with neural network machine learning for the diagnosis of orthognathic surgery. J. Craniofac. Surg. 2019; 30;1986–1989.

- 67) Lee SJ, Chung D, Asano A, Sasaki D, Maeno M, Ishida Y, Kobayashi T, Kuwajima Y, Da Silva JD, Nagai S. Diagnosis of Tooth Prognosis Using Artificial Intelligence. Diagnostics (Basel). 2022;12(6):1422.
- 68) Abdalla-Aslan R, Yeshua T, Kabla D, Leichter I, Nadler C. An artificial intelligence system using machine-learning for automatic detection and classification of dental restorations in panoramic radiography. Oral Surgery, Oral Medicine, Oral Pathology and Oral Radiology. 2020;130(5):593-602.
- 69) Cantu AG, Gehrung S, Krois J, et al. Detecting caries lesions of different radiographic extension on bitewings using deep learning. J Dent. 2020;100:103425.
- 70) Askar H, Krois J, Rohrer C, et al. Detecting white spot lesions on dental photography using deep learning: A pilot study. J Dent. 2021;107:103615.
- 71) Hung K, Montalvao C, Tanaka R, Kawai T, Bornstein MM. The use and performance of artificial intelligence applications in dental and maxillofacial radiology: A systematic review. Dentomaxillofac Radiol. 2020;49:20190107.
- 72) Lin PL, Huang PW, Huang PY, Hsu HC. Alveolar bone-loss area localization in periodontitis radiographs based on threshold segmentation with a hybrid feature fused of intensity and the H-value of fractional Brownian motion model. Comput Methods Programs Biomed. 2015;121:117-26.
- 73) Lin PL, Huang PY, Huang PW. Automatic methods for alveolar bone loss degree measurement in periodontitis periapical radiographs. Comput Methods Programs Biomed. 2017;148:1-11.
- 74) Carmody DP, McGrath SP, Dunn SM, van der Stelt PF, Schouten E: Machine classification of dental images with visual search. Acad Radiol. 2001; 8:1239-46.
- 75) Endres MG, Hillen F, Salloumis M, et al.: Development of a deep learning algorithm for periapical disease detection in dental radiographs. Diagnostics (Basel). 2020; 10:10.3390/diagnostics10060430
- 76) Naik M, de Ataide ID, Fernandes M, Lambor R. Future of endodontics. Int J Curr Res. 2016; 8:016.
- 77) Okada K, Rysavy S, Flores A, Linguraru MG. Noninvasive differential diagnosis of dental periapical lesions in cone-beam CT scans. Med Phys. 2015;42:1653-65.
- 78) Lahoud P, EzEldeen M, Beznik T, Willems H, Leite A, Van Gerven A, Jacobs R: Artificial intelligence for fast and accurate 3-dimensional tooth segmentation on cone-beam computed tomography. J Endod. 2021, 47:827-35.